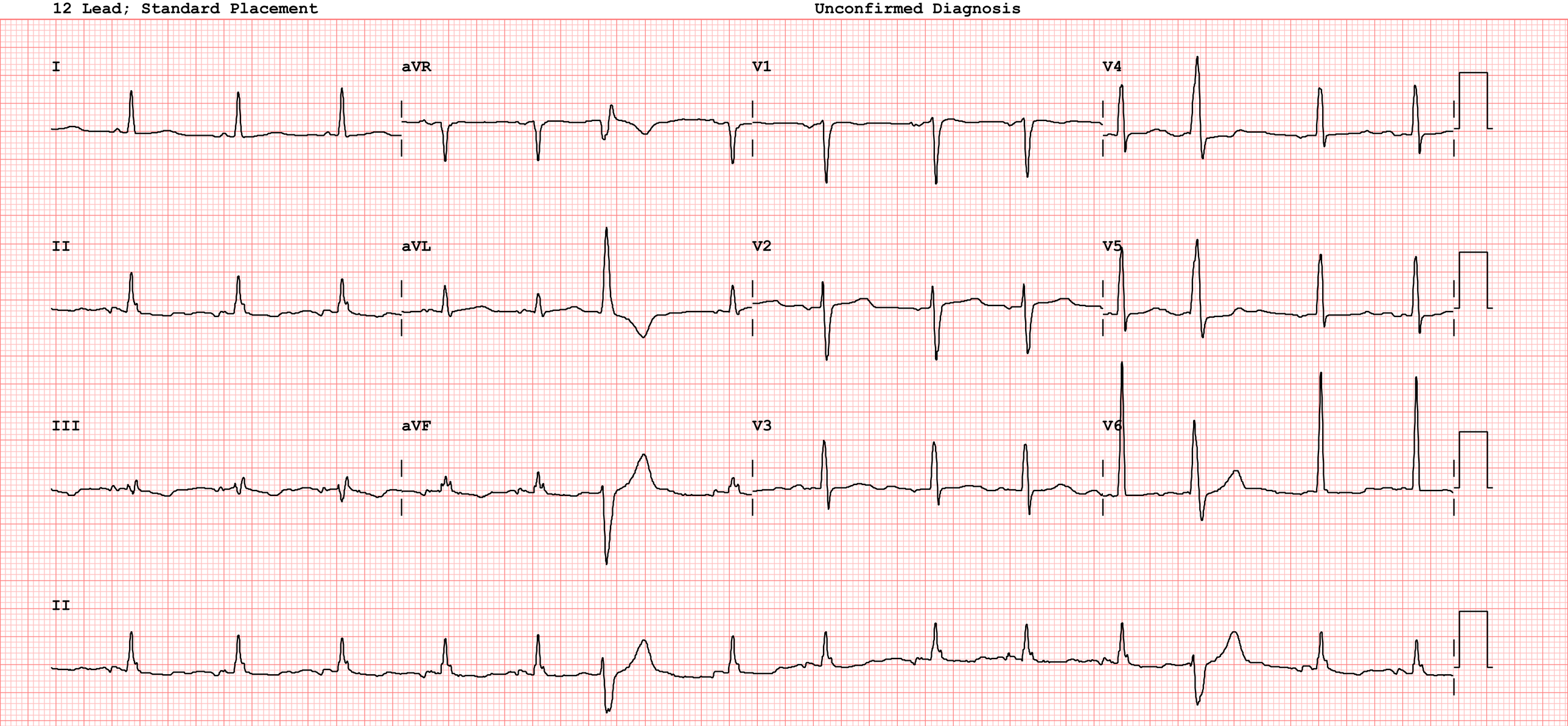
PODILA SUMALATHA 07/03/2024 11:07:59

28 Years Female SRINIVASA HEART CENTRE,HNK,WGL.

Rate	85	. SINUS RHYTHM	normal P axis, V-rate 50- 99
RR	706	. MULTIPLE VENTRICULAR PREMATURE COMPLEXES	V complexes w/ short R-R intervls
PR	145	. BORDERLINE T ABNORMALITIES, INFERIOR LEADS	T flat/neg, II III aVF
QRSD	96		
QT	370		
QTcB	440		
QTcF	416		
--AXIS--			
P	5		
QRS	32		
T	-50		

- ABNORMAL ECG -

12 Lead; Standard Placement Unconfirmed Diagnosis



Device: Speed: 25 mm/sec Limb: 10 mm/mV Chest: 10.0 mm/mV F 60~ 0.15-150 Hz 100B CL P?